# Compensation Claims for Sub-substandard Care of Patients with Gastroentero-pancreatic Neuroendocrine Tumors: A Nationwide Descriptive Study of Cases Between 2005-2016 in Norway

KARI F. DESSERUD<sup>1</sup>, IDA BUKHOLM<sup>2</sup> and JON ARNE SØREIDE<sup>1,3</sup>

<sup>1</sup>Department of Gastrointestinal Surgery, Stavanger University Hospital, Stavanger, Norway; <sup>2</sup>The Norwegian System of Compensation to Patients (NPE), Oslo, Norway; <sup>3</sup>Department of Clinical Medicine, University of Bergen, Bergen, Norway

**Abstract.** Background: Management of patients with neuroendocrine tumors of the gastrointestinal tract or pancreas (GEP-NENs) poses diagnostic and therapeutic challenges. This study described the medico-legal claims reported to a national governmental system that oversees compensation to patients with GEP-NENs Materials and Methods: An electronic search of the Norwegian System of Compensation to Patients database was performed to identify claims evaluated between 2005-2016. The clinical information and the medico-legal evaluation were reviewed. Results: We identified seven patients, five women and two men, with a median age of 57 (range=47-73) years. Delayed diagnosis (median diagnostic delay of 18 (range=6-48) months) was the main cause for claims in six out of the seven patients). Four patients received financial compensation based on the claim judgement. Conclusion: This review of claims that were evaluated by the Norwegian System of Compensation to Patients showed that a timely diagnosis of GEP-NENs remains a clinical challenge.

Neuroendocrine tumors are found in a heterogeneous group of patients. In recent decades, there have been important advances both in terms of our understanding of the underlying biology of these tumors and also with regard to patient management (1). Still, these tumors are regarded as being rare, with a reported annual incidence of 4-6/100,000

Correspondence to: Professor Jon Arne Søreide, MD, Ph.D., FACS, Department of Gastrointestinal Surgery, Stavanger University Hospital, N- 4068 Stavanger, Norway. Mobile: +47 90531770, e-mail: jonarne.soreide@uib.no

Key Words: Neuroendocrine tumors, gastroentero-pancreatic neuroendocrine neoplasms, diagnostic delay, litigation, claim, medico-legal.

for gastro-entero-pancreatic neuroendocrine tumors (GEP-NENs), although the trend is for an increasing incidence (2, 3). The clinical symptoms are often vague and non-specific (1, 4, 5), and imaging may also be challenging (6). Thus, a final diagnosis can be delayed for 5-7 years (7). This may in particular apply to patients with multiple endocrine neoplasia syndrome (MEN) (8). A multidisciplinary treatment approach is needed in most patients, and challenges remain despite guidelines that address clinical decision-making and management of these patients (9-12).

In Norway, patients who regard themselves managed by substandard treatment by the healthcare system, including an injury, are encouraged to apply for compensation to the Norwegian System of Compensation to Patients [NPE; Norsk pasientskadeerstatning (www.npe.no)] (13). In line with other Nordic countries, the Norwegian compensation system is a no-blame system, *i.e.* full compensation can be offered without anyone being proven guilty of malpractice. According to this particular legislation, compensation is given if the injury is assumed to be a result of an error or omission in treatment, and the patient must have sustained a financial loss (13).

This study investigated claims reported to the NPE by patients with GEP-NENs in the past decade (2005-2016).

### **Materials and Methods**

The NPE. Until the late 1980s, compensation claims in Norway required the patient to prove negligent behavior by the healthcare provider or physician. The result of this high standard was that few patients submitted claims for compensation. However, in the late 1980s, it had become politically expedient to promote the prospective introduction of hospital liability, irrespective of blame or negligence.

A temporary regulation established in 1988 was succeeded by the Act on Patient Injury Compensation. This went into effect in the public health sector on January 1, 2003 and in the private health

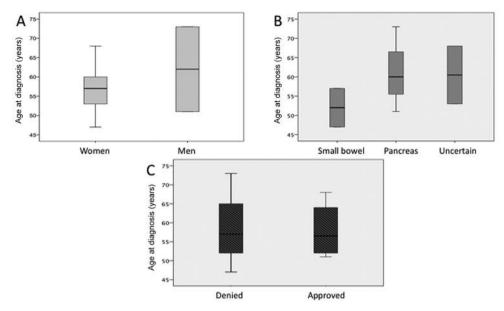

Figure 1. Age at diagnosis according to sex (A), primary tumor location (B), and claim evaluation (C) (n=7).

sector on January 1, 2009. The NPE, which handled the temporary regulation, became a public agency under the Department of Health and Care Services, and was given the task of handling the compensation claims. Over the past few years, some 5 000 new cases have been reported, and about the same number evaluated and a finally ruling issued. Between 29-32% of the claims were approved, and annually total financial compensation of about NOK 950 million ( $\approx$ 100 million  $\in$ ) being awarded by the government to around 1,500 patients, for an average compensation of  $\approx$ NOK 63,000/patient ( $\approx$ 6,600  $\in$ /patient).

Notably, there was a wide range in the compensation awarded. In order to be granted compensation, the patient injury must be found to be an error or omission in diagnosis, treatment or follow-up, and the patient must also have sustained a financial loss (13, 14).

In 2005, the NPE established an electronic database, using defined diagnostic groups, including ICD-10 diagnosis. We searched this database for GEP-NEN cases that were evaluated by the NPE between 2005-2016. It was not feasible to perform a manual search of relevant cases before 2005. The pertinent demographics, clinical and medico-legal information was retrieved from anonymous NPE cases to evaluate common characteristics and patterns. Case information was limited to anonymous specialist evaluation reports for the specific claim, including the final judgement and conclusion made by the Board of the NPE. No access to general information from hospital records or other sources with individual patient information was possible.

The study was approved by the Data Inspectorate of the NPE. (Approval number ST2017-1)

# Results

Between January 2005 and December 2016, a total of eight claims were registered with the NPE by patients with GEP-NEN. However, one of the claims was not related to the

diagnosis or management of GEP-NEN; rather, it was related to another malignant disease. This patient was, therefore, excluded from further evaluation.

Patients. Of the remaining seven patients, five were women and two were men. The median age was 57 (range=47-73) years, and the men were slightly older than the women (Figure 1). Cases were registered from all regions of the country. Most patients suffered clinically relevant co-morbidity.

Stage of disease and treatment provided. Except for one patient with a primary neuroendocrine pancreatic tumor (P-NET), all patients had advanced disease at the time of diagnosis. The primary tumor location was the pancreas in three patients, the small bowel in two, and was uncertain in the other two, although the primary tumor was suggested to be in the small intestine. The tumors were in general welldifferentiated, with a low Ki67 index (<3%), although the single patient with advanced P-NET had a Ki67 index of 15% at the time of diagnosis (delayed). Only a single patient with a P-NET was surgically treated with a curative intent. However, another patient with advanced disease from a primary small intestinal NET underwent debulking. The remaining five patients received non-operative treatments with somatostatin analogs, various chemotherapy or targeted therapies, either alone or as combination treatment.

The claims. Each case was evaluated by at least one Board-certified specialist who had experience in clinical oncology, gastrointestinal surgery, thoracic surgery, radiology or

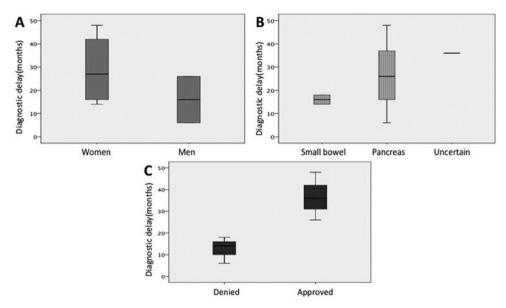

Figure 2. Diagnostic delay according to sex (A), primary tumor location (B), and claim evaluation (C) (n=6).

Table I. Patient and claim characteristics according to claim evaluation. Characteristics did not differ significantly between the two groups.

	Denied (n=3)	Approved (n=4)
Gender, M:F	1:2	1:3
Age, years*	57 (47-73)	56.5 (51-68)
Diagnostic delay, months*	14 (6-18)	36 (26-48)
Time between patient treatment and legal decision, months*	36 (15-46)	61.5 (47-85)

<sup>\*</sup>Continuous variables were not normally distributed; they are reported as median (range), and were compared using the Mann-Whitney U-test.

gynecology as appropriate for each individual case. The evaluations were based on case-sensitive instructions from the NPE Board. Several cases underwent medico-legal evaluations by more than one specialist.

The claim cases included delayed diagnosis in six out of the seven patients, with a median diagnostic delay of 18 (range=6-48) months; 27 (range=14-48) months in women and 16 (range=6-26) months in men (Figure 2). Of seven cases, three were refused for any form of financial compensation, and the other four received compensation of between NOK 50,000-1,000,000 (median=NOK 500,000 ≈52,400 €). The time from the undesired event to a final conclusion in the cases was a median of 47 (range=15-85) months for the seven cases. This time period was shorter (median=36 months) in the rejected cases as compared to that for which a financial compensation was approved (median=72 months), but this difference was not statistically significant (Table I).

The reason for compensation included delayed diagnosis (delays of 36-48 months) in 3 patients. This delay was regarded as being important for the management in these cases. One patient was not treated according to current practice guidelines (9, 10) at the time of diagnosis, and suffered serious side-effects from inappropriate treatment with cisplatin and etoposide for several months when somatostatin analogs should have been used. Compensation was offered because the suffering related to obvious side-effects associated with use of the wrong medications, even though the prognosis of this patient was not considered as being jeopardized by the mistreatment.

When financial compensation was rejected, it was because the specialist evaluations concluded that malpractice could not be found. A 6-month delayed diagnosis in one patient with seriously advanced disease at the time of diagnosis did not support the need for any compensation because there were no financial losses. Moreover, the delay was not considered to have affected treatment options or the outcome of this particular patient. Two patients had their final diagnosis delayed (14 and 18 months, respectively) because their vague clinical symptoms were misinterpreted as symptoms of menopause by a gynecologist, and similar symptoms were considered to be withdrawal symptoms in a psychiatric patient.

### Discussion

To the best of our knowledge, there are no other reports that describe a nationwide governmental medico-legal approach to claims from patients with GEP-NENs.

Diagnostic delay was the main reason for most of these claims, which is in accordance with findings of previous study (7), and which is recognized by most of the physicians involved in the management of these patients. The rarity of patients with GEP-NEN, and the often inconsistent and vague nature of symptoms, makes symptom interpretation difficult, which again causes time delay until a correct diagnosis is made. Notably, two out of the seven patients had flushing that was misinterpreted.

There are various challenges in diagnosing and managing patients with GEP-NEN (6, 15-23). In general, patients with vague abdominal pain are seen by general practitioners as well as specialists at a hospital. It can be hard to judge whether further work-up is warranted for individual patients. Nonetheless, the fact remains that a significant proportion of patients are discharged from hospital with undiagnosed malignant disease (24). Less often, functional GEP-NENs themselves can pose obstacles in diagnosis. For example, case reports describe the following: an insulinoma that was encountered in pregnancy (25); an epilepsy misdiagnosis that was not corrected for several years (26); a pancreatic tumor that caused hypoglycemic syndrome without hyperinsulinemia (27); and a pancreatic somatostatinoma presenting with severe hypoglycemia (22). The increasing number of patients eventually admitted to hospital for various symptoms and complaints after previous surgery for obesity presents novel diagnostic challenges, and misdiagnosis of a carcinoid syndrome as a malabsorptive syndrome has been reported (28). Inappropriate biopsy of or an immediate operative approach to an adrenal tumor or suspicious retroperitoneal masses without biochemical testing can be dangerous in the case of a catecholamine-secreting neoplasm (29). Further more, gastrinomas are rare NETs, and although elevation of serum gastrin is common, hypergastrinemia may be explained by other causes (e.g. use of proton pump inhibitor), that make it difficult to arrive at a correct diagnosis (5). Chromogranin A (CgA) is a widely used biomarker for NETs (10). As a single factor, elevation of CgA is not diagnostic of GEP-NEN. But in the diagnostic work-up, this circulating marker may add to the diagnostic picture, although the interpretation of elevation is not always straight-forward (30, 31).

There are several possible pitfalls regarding timely diagnosis and proper treatment of GEP-NENs. Diagnostic delay was the main cause of claim in this series, and is in general suggested to be a major cause (7). However, in a setting with other criteria for legal actions [i.e. general claims to the Nation Board of Health Supervision (Statens helsetilsyn)] the number and causes of claims and legal processes might be different.

This study was limited by its small size (seven patients), and by the fact that the Authors had limited access to patient information (i.e. only the experts' evaluation reports, and the conclusion made of the NPE were used; there were no access to detailed information from hospital records or other sources). Therefore, no detailed comparisons were made between patients, and general conclusions could not be drawn. More over, our intention was not to evaluate the appraisals made by our fellow physicians or the NPE board. Rather, we aimed to describe the number of claims by patients with GEP-NEN in the NPE database, and determine whether any particular patterns emerged from review of those cases. During the same time period, there might have been other cases that were reported directly to the governmental National Board of Health Supervision (Statens helsetilsyn) or that were involved in civil court processes. While this limits a broader view of this topic, the information provided in this study nevertheless adds to the discussion of the management of patients with GEP-NENs.

## References

- 1 Öberg K: Neuroendocrine gastro-enteropancreatic tumors from eminence based to evidence-based medicine a scandinavian view. Scand J Gastroenterol *50*(*6*): 727-739, 2015.
- 2 Sandvik OM, Søreide K, Gudlaugsson E, Kvaløy JT and Søreide JA: Epidemiology and classification of gastroenteropancreatic neuroendocrine neoplasms using current coding criteria. Br J Surg 103(3): 226-232, 2016.
- 3 Boyar Cetinkaya R, Aagnes B, Thiis-Evensen E, Tretli S, Bergestuen DS and Hansen S: Trends in incidence of neuroendocrine neoplasms in norway: A report of 16,075 cases from 1993 through 2010. Neuroendocrinology 104(1): 1-10, 2017.
- 4 Schott M and Oberg K: Neuroendocrine neoplasms. Horm Metab Res *43(12)*: 823-824, 2011.
- 5 Sun QK, Wang W, Zhou HC, Lv Y, Yu JH, Ma JL, Jia WD and Xu GL: Misdiagnosed gastrinoma: A case report. Oncol Lett 7(6): 2089-2092, 2014.
- 6 Vernuccio F, Borhani AA, Dioguardi Burgio M, Midiri M, Furlan A and Brancatelli G: Common and uncommon pitfalls in pancreatic imaging: It is not always cancer. Abdom Radiol 41(2): 283-294, 2016.
- 7 Modlin IM, Kidd M, Latich I, Zikusoka MN and Shapiro MD: Current status of gastrointestinal carcinoids. Gastroenterology *128*(6): 1717-1751, 2005.
- 8 van Leeuwaarde RS, van Nesselrooij BP, Hermus AR, Dekkers OM, de Herder WW, van der Horst-Schrivers AN, Drent ML, Bisschop PH, Havekes B, Vriens MR, de Laat JM, Pieterman

- CR and Valk GD: Impact of delay in diagnosis in outcomes in men1: Results from the Dutch Men1 study group. J Clin Endocrinol Metab 101(3): 1159-1165, 2016.
- 9 Boudreaux JP, Klimstra DS, Hassan MM, Woltering EA, Jensen RT, Goldsmith SJ, Nutting C, Bushnell DL, Caplin ME, Yao JC and North American Neuroendocrine Tumor S: The nanets consensus guideline for the diagnosis and management of neuroendocrine tumors: Well-differentiated neuroendocrine tumors of the jejunum, ileum, appendix, and cecum. Pancreas 39(6): 753-766, 2010.
- 10 Janson ET, Sørbye H, Welin S, Federspiel B, Grønbæk H, Hellman P, Ladekarl M, Langer SW, Mortensen J, Schalin-Jantti C, Sundin A, Sundlov A, Thiis-Evensen E and Knigge U: Nordic guidelines 2014 for diagnosis and treatment of gastro-enteropancreatic neuroendocrine neoplasms. Acta Oncol 53(10): 1284-1297, 2014.
- 11 O'Toole D, Kianmanesh R and Caplin M: Enets 2016 consensus guidelines for the management of patients with digestive neuroendocrine tumors: An update. Neuroendocrinology 103(2): 117-118, 2016.
- 12 Strosberg JR, Halfdanarson TR, Bellizzi AM, Chan JA, Dillon JS, Heaney AP, Kunz PL, O'Dorisio TM, Salem R, Segelov E, Howe JR, Pommier RF, Brendtro K, Bashir MA, Singh S, Soulen MC, Tang L, Zacks JS, Yao JC and Bergsland EK: The north american neuroendocrine tumor society consensus guidelines for surveillance and medical management of midgut neuroendocrine tumors. Pancreas 46(6): 707-714, 2017.
- 13 Thomassen KM: When is a patient entitled to claim injury compensation? Tidsskr Nor Laegeforen 124: 1812-1813, 2004.
- 14 Andreasen S, Backe B and Oian P: Claims for compensation after alleged birth asphyxia: A nationwide study covering 15 years. Acta Obstet Gynecol Scand 93(2): 152-158, 2014.
- 15 Kaltsas G, Androulakis, II, de Herder WW and Grossman AB: Paraneoplastic syndromes secondary to neuroendocrine tumours. Endocr Relat Cancer 17(3): R173-193, 2010.
- 16 Bajetta E, Catena L, Ducceschi M, Pusceddu S, Milione M, Maccauro M, Bajetta R, Procopio G, Buzzoni R, Formisano B, Di Guardo L and Platania M: Pitfalls in the diagnosis of neuroendocrine tumors: Atypical clinical and radiological findings as cause of medical mistakes. Tumori 95(4): 501-507, 2009.
- 17 Gong Y, DeFrias DV and Nayar R: Pitfalls in fine-needle aspiration cytology of extraadrenal paraganglioma. A report of 2 cases. Acta Cytol 47(6): 1082-1086, 2003.
- 18 Imamura M, Nakamoto Y, Uose S, Komoto I, Awane M and Taki Y: Diagnosis of functioning pancreaticoduodenal neuroendocrine tumors. J Hepatobiliary Pancreat Sci 22(8): 602-609, 2015.
- 19 Modlin IM, Gustafsson BI, Moss SF, Pavel M, Tsolakis AV and Kidd M: Chromogranin a – biological function and clinical utility in neuro endocrine tumor disease. Ann Surg Oncol 17(9): 2427-2443, 2010.
- 20 Catena L, Bichisao E, Milione M, Valente M, Platania M, Pusceddu S, Ducceschi M, Zilembo N, Formisano B and Bajetta E: Neuroendocrine tumors of unknown primary site: Gold dust or misdiagnosed neoplasms? Tumori 97(5): 564-567, 2011.

- 21 Dero I, De Pauw M, Borbath I, Delaunoit T, Demetter P, Demolin G, Hendlisz A, Pattyn P, Pauwels S, Roeyen G, Van Cutsem E, Van Hootegem P, Van Laethem JL, Verslype C and Peeters M: Carcinoid heart disease a hidden complication of neuroendocrine tumours. Acta Gastroenterol Belg 72(1): 34-38, 2009.
- 22 He X, Wang J, Wu X, Kang L and Lan P: Pancreatic somatostatinoma manifested as severe hypoglycemia. J Gastrointestin Liver Dis 18(2): 221-224, 2009.
- 23 Kann PH, Wirkus B, Keth A and Goitom K: Pitfalls in endosonographic imaging of suspected insulinomas: Pancreatic nodules of unknown dignity. Eur J Endocrinol 148(5): 531-534, 2003.
- 24 Laurell H, Hansson LE and Gunnarsson U: Why do surgeons miss malignancies in patients with acute abdominal pain? Anticancer Res 26(5B): 3675-3678, 2006.
- 25 Rehfeld JF, Bardram L, Hilsted L, Poitras P and Goetze JP: Pitfalls in diagnostic gastrin measurements. Clin Chem 58(5): 831-836, 2012.
- 26 Ma H, Zhang XP, Zhang Y, Lu HD, Wang JT, Zhang Y and Wu XB: Pancreatic insulinoma misdiagnosed as epilepsy for eight years: A case report and literature review. Intern Med 54(12): 1519-1522, 2015.
- 27 Perez-Pevida B, Idoate MA, Fernandez-Landazuri S, Varo N and Escalada J: Hypoglycemic syndrome without hyperinsulinemia. A diagnostic challenge. Endocr Pathol 27(1): 50-54, 2016.
- 28 Lopez-Tomassetti Fernandez EM, Arteaga Gonzalez I, Diaz Luis H and Carrillo Pallares A: Carcinoid syndrome misdiagnosed as a malabsorptive syndrome after biliopancreatic diversion. Obes Surg 17(7): 989-992, 2007.
- 29 Vanderveen KA, Thompson SM, Callstrom MR, Young WF Jr., Grant CS, Farley DR, Richards ML and Thompson GB: Biopsy of pheochromocytomas and paragangliomas: Potential for disaster. Surgery 146(6): 1158-1166, 2009.
- 30 Jianu CS, Fossmark R, Syversen U, Hauso O and Waldum HL: A meal test improves the specificity of chromogranin a as a marker of neuroendocrine neoplasia. Tumour Biol 31(5): 373-380, 2010.
- 31 Marotta V, Nuzzo V, Ferrara T, Zuccoli A, Masone M, Nocerino L, Del Prete M, Marciello F, Ramundo V, Lombardi G, Vitale M, Colao A and Faggiano A: Limitations of chromogranin a in clinical practice. Biomarkers *17*(*2*): 186-191, 2012.

Received June 21, 2017 Revised August 10, 2017 Accepted August 24, 2017