## Complete Response Obtained by Bortezomib plus Dexamethasone in a Patient with Relapsed Multiple Myeloma with Multiple Plasmacytomas

TOSHIHIRO FUKUSHIMA, TAKUJI NAKAMURA, MIYUKI MIKI, TOMOYUKI SAKAI, HARUKA IWAO, AKIO NAKAJIMA, TOSHIOKI SAWAKI, YOSHIMASA FUJITA, MASAO TANAKA, YASUFUMI MASAKI, YUKO HIROSE and HISANORI UMEHARA

Department of Hematology and Immunology, Kanazawa Medical University, Ishikawa, Japan

Abstract. Background: A case of relapsed multiple myeloma (MM) with multiple plasmacytomas of the parietal bone and the right orbit in which was achieved a complete response with bortezomib plus dexamethasone (BD) therapy is reported. A Japanese woman with Bench-Jones lambdatype MM who achieved a plateau phase with nine courses of melphalan plus prednisolone therapy complained of right exophthalmos and numbness around her mouth. Computed tomographic (CT) scan and T2-weighted magnetic resonance imaging showed tumours at the parietal bone and the right orbit. A tumour biopsy from the parietal bone revealed the histological morphology of a plasmacytoma. She was therefore diagnosed with relapsed MM with multiple plasmacytomas, and received BD therapy. A CT scan after the end of the second course of treatment revealed the disappearance of the plasmacytomas. At the end of the fifth course, no lambda light chain was detected by immunofixation of serum and urine, and the pathological plasma cells in bone marrow were fewer than 5%; therefore, she had achieved a complete response. The time to disease progression from the first course of BD therapy and the treatment-free interval were 400 days and 134 days, respectively. Conclusion: This case report indicates that bortezomib may be a promising agent for MM with multiple plasmacytomas.

Multiple myeloma (MM) is a haematological malignancy characterized by monoclonal proliferation of plasma cells and the presence of monoclonal immunoglobulin in serum and

*Key Words:* Multiple myeloma, plasmacytoma, bortezomib, dexamethasone.

urine. Its common clinical features are anaemia, renal dysfunction, osteolysis and hypercalcaemia (1, 2). In the past decade, there have been major advances as a result of new anti-myeloma agents (3). A proteasome inhibitor, bortezomib, is one of these new agents (4, 5) and has been successfully used for the treatment of MM (6-8).

However, the development of plasmacytomas has been seen at the time of diagnosis or during the course of MM (9). Although the development of plasmacytomas is considered to be associated with aggressive disease and a poor prognosis of MM (10), a treatment strategy for MM with multiple plasmacytomas has not been established.

Recent reports have mentioned the efficacy of bortezomib for extramedullary plasmacytomas or MM with plasmacytomas (11-20). In this case study, a patient is reported with relapsed MM with multiple plasmacytomas of the parietal bone and the right orbit who achieved a complete response with bortezomib plus dexamethasone (BD) therapy.

## **Case Report**

A previously healthy 68-year-old Japanese woman was referred to the host hospital with lumbago in July 2007. A radiographic bone survey revealed multiple osteolytic lesions in the skull, spines, ribs, humerus, thighbones and pelvic bones. Her peripheral blood analysis showed anaemia (haemoglobin 9.3 g/dl), but the white blood cell and platelet counts were normal. The bone marrow was normocellular and contained 22% pathological plasma cells, which were positive for CD138, CD79α and cytoplasmic lambda light chain, and negative for CD20 and T-cell markers. Lambda light chain was detected by immunofixation of serum and urine. Serum albumin and B2microglobulin were 44 g/l and 6.6 µg/ml, respectively; therefore, she was diagnosed with Bench-Jones lambda-type MM (stage 3 and stage III-A according to the International Staging System, and Durie and Salmon Staging System, respectively). At the time of initial diagnosis, no plasmacytomas were detected by a whole-body computed

*Correspondence to:* Toshihiro Fukushima, MD, Ph.D., Department of Hematology and Immunology, Kanazawa Medical University, 1-1 Daigaku, Uchinada, Ishikawa 920-0293, Japan. Tel: +81 762869211, Fax: +81 762869290, e-mail: tfukus@kanazawa-med.ac.jp

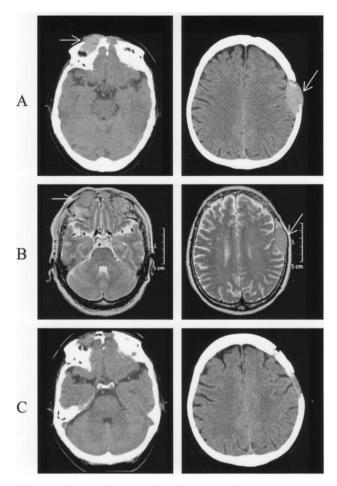

Figure 1. Computed tomographic (CT) scan and magnetic resonance imaging (MRI) before and after bortezomib plus dexamethasone (BD) therapy. A: CT scan before BD therapy. B: MRI before BD therapy. Arrows indicate plasmacytomas at the parietal bone and right orbit. C: CT scan at the end of the second course of BD therapy. Plasmacytomas disappeared despite osteolytic lesions.

tomographic (CT) scan. She achieved a plateau phase with nine courses of melphalan plus prednisolone (MP) therapy. Two months after the last MP therapy, she complained of right exophthalmos and numbness around her mouth. CT scan and T2-weighted magnetic resonance imaging (MRI) showed tumours at the parietal bone (size: 40×20 mm) and the right orbit (size: 30×25 mm) (Figure 1A, B). A tumour biopsy from the parietal bone revealed the histological morphology of a plasmacytoma (Figure 2). The bone marrow was normocellular and contained 23% pathological plasma cells. Bone marrow cell karyotyping revealed multi-complex abnormalities, including chromosome 13 deletion in metaphases which had not been detected at the diagnosis of MM in 2007. She was diagnosed with relapsed MM with multiple plasmacytomas. BD therapy was chosen to achieve rapid control of MM, especially plasmacytomas. Bortezomib at 1.3 mg/m<sup>2</sup> was

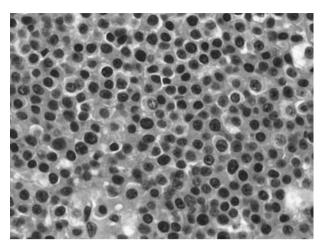

Figure 2. Tumour biopsy from the parietal bone. The diffuse infiltration of plasma cells was compatible with the histological morphology of a plasmacytoma.

administered intravenously at days 1, 4, 8 and 11 of each 21day cycle during the first and second courses. Dexamethasone (10 mg/body/day) was given orally on the day of and day after bortezomib treatment. During the first course of BD therapy, the right exophthalmos and numbness around her mouth disappeared completely. A CT scan at the end of the second course of BD therapy revealed the disappearance of the plasmacytomas despite osteolytic lesions (Figure 1C). Subsequently, 1.3 mg/m<sup>2</sup> bortezomib was administered at day 1, 8, 15 and 22 of each 35-day cycle during the third and seventh courses of BD therapy. At the end of the fifth course, no lambda light chain was detected by immunofixation of serum and urine, and the pathological plasma cells in bone marrow were fewer than 5%; therefore, she had achieved a complete response according to the criteria of the International Myeloma Working Group (21) and BD therapy was ended after the seventh course.

The most severe adverse event assessed by the National Cancer Institute's Common Terminology Criteria for Adverse Events, version 3.0 was thrombocytopenia (grade 3 during the first and second courses and grade 1 during the third and seventh courses) which recovered by the next course. Four months after the last BD therapy, her MM clinically relapsed again associated with plasmacytoma of the vertebral canal. The time to disease progression from the first course of BD therapy and the treatment-free interval were 400 days and 134 days, respectively.

## Discussion

Extramedullary involvement has been reported in one-third of patients at diagnosis or during the course of MM (9). Although the development of plasmacytomas is considered to be associated with aggressive disease and a poor prognosis of MM (10), a treatment strategy for MM with multiple plasmacytomas has not been established.

Because plasmacytomas have elevated angiogenic activity (22), anti-angiogenic agents may be effective. Thalidomide has been considered an anti-angiogenic agent (23) and is effective for MM (24, 25): However, there are some reports that thalidomide is not effective for plasmacytomas (10, 26, 27); some patients showed progression of the plasmacytomas despite a good serological response (26, 27). The reasons for the different response to thalidomide of bone marrow and plasmacytomas are unknown, but the anti-angiogenic activity of thalidomide might be insufficient to inhibit the growth of plasmacytomas. Indeed, in *in vivo* models, the inhibitory effect of thalidomide on angiogenesis was lower than that of lenalidomide (28).

Bortezomib is a proteasome inhibitor with significant activity in MM (4, 5), and its clinical efficacy has been established in previous studies (6-8). Thalidomide is effective in patients with relatively indolent disease while bortezomib is also effective in patients with more aggressive myeloma. It was reported that bortezomib appears to overcome the poor prognosis of chromosome 13 deletion (29). Furthermore, some reports have mentioned the efficacy of bortezomib for extramedullary plasmacytomas or MM with plasmacytomas (11-20). In this patient, despite chromosome 13 deletion, plasmacytomas disappeared quickly, and a complete response was obtained by BD therapy. Roccaro et al. reported that bortezomib inhibited the proliferation of multiple myeloma patient-derived endothelial cells and human umbilical vein endothelial cells in a dose- and time-dependent manner, and down-regulated vascular endothelial growth factor. interleukin-6, insulin-like growth factor-I, angiopoietin 1 (Ang1), and Ang2 transcription (30). These anti-angiogenic properties of bortezomib may contribute to its clinical efficacy for plasmacytomas.

In conclusion, this case report indicates that bortezomib may be a promising agent for extramedullary plasmacytomas or MM with multiple plasmacytomas. Prospective trials should be conducted to confirm the efficacy of bortezomib for extramedullary plasmacytomas or MM with plasmacytomas.

## References

- Kyle RA and Rajkumar SV: Multiple myeloma. N Engl J Med 351: 1860-1873, 2004.
- 2 International Myeloma Working Group: Criteria for the classification of monoclonal gammopathies, multiple myeloma and related disorders: a report of the International Myeloma Working Group. Br J Haematol 121: 749-757, 2003.
- 3 Caers J, Vande broek I, De Raeve H, Michaux L, Trullemans F, Schots R, Van Camp B and Vanderkerken K: Multiple myelomaan update on diagnosis and treatment. Eur J Haematol 81: 329-343, 2008.

- 4 Hideshima T, Mitsiades C, Akiyama M, Hayashi T, Chauhan D, Richardson P, Schlossman R, Podar K, Munshi NC, Mitsiades N and Anderson KC: Molecular mechanisms mediating antimyeloma activity of proteasome inhibitor PS-341. Blood *101*: 1530-1534, 2003.
- 5 Hideshima T, Mitsiades C, Tonon G, Richardson PG and Anderson KC: Understanding multiple myeloma pathogenesis in the bone marrow to identify new therapeutic targets. Nat Rev Cancer 7: 585-598, 2007.
- 6 Richardson PG, Sonneveld P, Schuster M, Irwin D, Stadtmauer E, Facon T, Harousseau JL, Ben-Yehuda D, Lonial S, Goldschmidt H, Reece D, Miguel JS, Bladé J, Boccadoro M, Cavenagh J, Alsina M, Rajkumar SV, Lacy M, Jakubowiak A, Dalton W, Boral A, Esseltine DL, Schenkein D and Anderson KC: Extended followup of a phase 3 trial in relapsed multiple myeloma: final time-toevent results of the APEX trial. Blood *110*: 3557-3560, 2007.
- 7 Richardson PG, Sonneveld P, Schuster MW, Irwin D, Stadtmauer EA, Facon T, Harousseau JL, Ben-Yehuda D, Lonial S, Goldschmidt H, Reece D, San-Miguel JF, Bladé J, Boccadoro M, Cavenagh J, Dalton WS, Boral AL, Esseltine DL, Porter JB, Schenkein D and Anderson KC; Assessment of Proteasome Inhibition for Extending Remissions (APEX) Investigators: Bortezomib or high-dose dexamethasone for relapsed multiple myeloma. N Engl J Med 352: 2487-2498, 2005.
- 8 San Miguel JF, Schlag R, Khuageva NK, Dimopoulos MA, Shpilberg O, Kropff M, Spicka I, Petrucci MT, Palumbo A, Samoilova OS, Dmoszynska A, Abdulkadyrov KM, Schots R, Jiang B, Mateos MV, Anderson KC, Esseltine DL, Liu K, Cakana A, van de Velde H and Richardson PG; VISTA Trial Investigators: Bortezomib plus melphalan and prednisone for initial treatment of multiple myeloma. N Engl J Med *359*: 906-917, 2008.
- 9 Bladé J, Kyle RA and Greipp PR: Presenting features and prognosis in 72 patients with multiple myeloma who were younger than 40 years. Br J Haematol *93*: 345-351, 1996.
- 10 Damaj G, Mohty M, Vey N, Dincan E, Bouabdallah R, Faucher C, Stoppa AM and Gastaut JA: Features of extramedullary and extraosseous multiple myeloma: a report of 19 patients from a single center. Eur J Haematol 73: 402-406, 2004.
- 11 Patriarca F, Prosdocimo S, Tomadini V, Vasciaveo A, Bruno B and Fanin R: Efficacy of bortezomib therapy for extramedullary relapse of myeloma after autologous and non-myeloablative allogeneic transplantation. Haematologica 90: 278-279, 2005.
- 12 Krauth MT, Bankier A, Valent P, Kalhs P and Drach J: Sustained remission including marked regression of a paravertebral plasmacytoma in a patient with heavily pretreated, relapsed multiple myeloma after treatment with bortezomib. Leuk Res 29: 1473-1477, 2005.
- 13 Paubelle E, Coppo P, Garderet L, Azizi L, Bories D, Gorin NC and Fouillard L: Complete remission with bortezomib on plasmocytomas in an end-stage patient with refractory multiple myeloma who failed all other therapies including hematopoietic stem cell transplantation: possible enhancement of graft-vs.tumor effect. Leukemia 19: 1702-1704, 2005.
- 14 Chim CS, Ooi GC, Loong F, Au AW and Lie AK: Bortezomib in primary refractory plasmacytoma. J Clin Oncol 23: 2426-2428, 2005.
- 15 Rosiñol L, Cibeira MT, Uriburu C, Yantorno S, Salamero O, Bladé J and Montserrat E: Bortezomib: an effective agent in extramedullary disease in multiple myeloma. Eur J Haematol 76: 405-408, 2006.

- 16 Pantelidou D, Tsatalas C, Margaritis D, Anastasiadis AG, Kaloutsi V, Argyropoulou P, Prassopoulos P and Bourikas G: Successful treatment of lymph node extramedullary plasmacytoma with bortezomib. Ann Hematol 85: 188-190, 2006.
- 17 Hughes M and Micallef-Eynaud P: Bortezomib in relapsed multiple myeloma complicated by extramedullary plasmacytomas. Clin Lab Haematol 28: 267-269, 2006.
- 18 Gozzetti A, Cerase A, Tarantino A, Fabbri A, Bocchia M, Pirrotta MT and Lauria F: Multiple myeloma involving the cavernous sinus: a report of 3 cases and response to bortezomib. Clin Lymphoma Myeloma 7: 376-378, 2007.
- 19 Dytfeld D, Matuszak M, Lewandowski K and Komarnicki M: Bortezomib in combination with thalidomide and dexamethasone – a successful treatment regimen in refractory extramedullary multiple myeloma. Ann Hematol 87: 253-254, 2008
- 20 Español I, Martínez A, López MD, Iturbe T, Tejedor A, García MC, Cavero S, Funes C and Ibáñez J: First report of a medullar cord compression secondary to osseous plasmacytoma successfully treated with bortezomib and dexamethasone. Leuk Res 34: e97-99, 2010.
- 21 Durie BG, Harousseau JL, Miguel JS, Bladé J, Barlogie B, Anderson K, Gertz M, Dimopoulos M, Westin J, Sonneveld P, Ludwig H, Gahrton G, Beksac M, Crowley J, Belch A, Boccadaro M, Cavo M, Turesson I, Joshua D, Vesole D, Kyle R, Alexanian R, Tricot G, Attal M, Merlini G, Powles R, Richardson P, Shimizu K, Tosi P, Morgan G and Rajkumar SV; International Myeloma Working Group: International uniform response criteria for multiple myeloma. Leukemia 20: 1467-1473, 2006.
- 22 Kumar S, Fonseca R, Dispenzieri A, Lacy MQ, Lust JA, Wellik L, Witzig TE, Gertz MA, Kyle RA, Greipp PR and Rajkumar SV: Prognostic value of angiogenesis in solitary bone plasmacytoma. Blood 101: 1715-1717, 2003.
- 23 D'Amato RJ, Loughnan MS, Flynn E and Folkman J: Thalidomide is an inhibitor of angiogenesis. Proc Natl Acad Sci USA 91: 4082-4085, 1994.
- 24 Singhal S, Mehta J, Desikan R, Ayers D, Roberson P, Eddlemon P, Munshi N, Anaissie E, Wilson C, Dhodapkar M, Zeddis J and Barlogie B: Antitumor activity of thalidomide in refractory multiple myeloma. N Engl J Med 341: 1565-1571, 1999.

- 25 Hulin C, Facon T, Rodon P, Pegourie B, Benboubker L, Doyen C, Dib M, Guillerm G, Salles B, Eschard JP, Lenain P, Casassus P, Azaïs I, Decaux O, Garderet L, Mathiot C, Fontan J, Lafon I, Virion JM and Moreau P: Efficacy of melphalan and prednisone plus thalidomide in patients older than 75 years with newly diagnosed multiple myeloma: IFM 01/01 trial. J Clin Oncol 27: 3664-3670, 2009.
- 26 Bladé J, Perales M, Rosiñol L, Tuset M, Montoto S, Esteve J, Cobo F, Villela L, Rafel M, Nomdedeu B and Montserrat E: Thalidomide in multiple myeloma: lack of response of softtissue plasmacytomas. Br J Haematol 113: 422-424, 2001.
- 27 Rosiñol L, Cibeira MT, Bladé J, Esteve J, Aymerich M, Rozman M, Segarra M, Cid MC, Filella X and Montserrat E: Extramedullary multiple myeloma escapes the effect of thalidomide. Haematologica 89: 832-836, 2004.
- 28 Lentzsch S, LeBlanc R, Podar K, Davies F, Lin B, Hideshima T, Catley L, Stirling DI and Anderson KC: Immunomodulatory analogs of thalidomide inhibit growth of Hs Sultan cells and angiogenesis *in vivo*. Leukemia 17: 41-44, 2003.
- 29 Jagannath S, Richardson PG, Sonneveld P, Schuster MW, Irwin D, Stadtmauer EA, Facon T, Harousseau JL, Cowan JM and Anderson KC: Bortezomib appears to overcome the poor prognosis conferred by chromosome 13 deletion in phase 2 and 3 trials. Leukemia 21: 151-157, 2007.
- 30 Roccaro AM, Hideshima T, Raje N, Kumar S, Ishitsuka K, Yasui H, Shiraishi N, Ribatti D, Nico B, Vacca A, Dammacco F, Richardson PG and Anderson KC: Bortezomib mediates antiangiogenesis in multiple myeloma via direct and indirect effects on endothelial cells. Cancer Res 66: 184-191, 2006.

Received May 17, 2010 Revised June 3, 2010 Accepted June 9, 2010